

Open Access

A Rare Case of Adult Aortic "Ring"

Clerici A, Barbero C* and Rinaldi M

Department of Cardiovascular and Thoracic Surgery, University of Torino, Città della Salute e della Scienza - San Giovanni Battista Hospital "Molinette", Torino, Italy

Clinical Image

A 74-year-old man was referred to our outpatient clinic after an accidental CT scan discovery, rare in elderly patients, of a balanced double aortic arch. The patient was totally asymptomatic. Figure 1 shows CT 3D reconstruction of anterior and lateral aspect of the anatomical variation. The same size arches formed a complete vascular ring encircling the trachea and esophagus without any sign

of compression or constriction. Right carotid and subclavian arteries originate from posterior branch, left carotid and subclavian arteries originate from anterior branch. Since indication to surgery was not deemed appropriate, a regular periodic follow up was instituted.

Conflicts of Interest

All authors disclose any conflicts of interest.

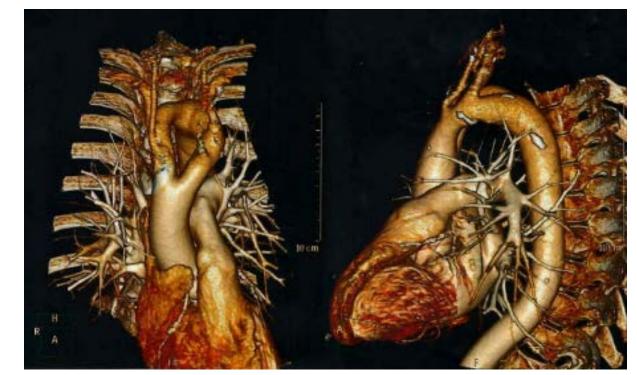

Figure 1: CT-scan 3D reconstruction of anterior and lateral aspect of the congenital anatomical variation. The same size arches formed a complete vascular ring encircling trachea and esophagus without sign of compression or constriction. Right carotid and subclavian arteries originate from posterior branch, left carotid and subclavian arteries originate from anterior branch.

*Corresponding author: Dr. Cristina Barbero, MD, PhD, Department of Cardiovascular and Thoracic Surgery, University of Torino, Città della Salute e della Scienza - San Giovanni Battista Hospital "Molinette", Torino, Italy, Tel: +39-011-6335511; Fax: +39-011-6336130; E-mail: cristina.barbero@unito.it

Received February 02, 2019; Accepted February 04, 2019; Published February 07, 2019

Citation: Clerici A, Barbero C, Rinaldi M (2019) A Rare Case of Adult Aortic "Ring". J Mol Genet Med 13: i101 doi:10.4172/1747-0862.1000i101

Copyright: ©2019 Clerici A, et al. This is an open-access article distributed under the terms of the Creative Commons Attribution License, which permits unrestricted use, distribution, and reproduction in any medium, provided the original author and source are credited