ISSN: 2165-7831

Open Access

The New Era for Advancements in Peripheral T-Cell Lymphoma: A Review

Srimanta Chandra Misra^{1*}, Gaetano Lucania¹, Valentina Guarino² and Alberto Santagostino²

¹Department of Hematology, Troyes General Hospital, Troyes, France

²Department of Pharmacy, Troyes General Hospital, Troyes, France

Abstract

Peripheral T-Cell Lymphomas (PTCL) are an uncommon and heterogeneous group of disorders arising from the innate and adaptive immune system. This review deals with the basis and major revisions to the current PTCL classification. Each entity in the 2016 classification has been reviewed on the basis of cell origin, genetic landscape and recent therapeutic options. The objective of this study was to conduct a review of the normal immune system, signalling pathways and tumor microenvironment in order to understand the heterogeneity of certain entities as well as to uncover the potential therapeutics. A brief evaluation of a normal immune system, implication of the JAK-STAT pathway and tumor microenvironment was performed to explain the heterogeneity of PTCL. Attempts were also made to optimize current standard and personalized management approaches. Fulfilling the current unmet needs in PTCL require optimization of the intensity and number of courses of chemotherapy in first-line treatment, choosing the right strategy of intensification such as ASCT versus improved HSCT and lastly, tailoring the salvage treatment within the currently available options including HSCT, chemo-immunotherapy and targeted therapy. Further knowledge would pave a better future to better manage PTCL.

Keyword: Peripheral t-cell lymphoma • PTCL • Tumor microenvironment • Signaling pathways

Abbreviations AITL: Angioimmunoblastic T-cell Lymphoma; ASCT: Autologous stem cell transplant; ATLL: Anaplastic Large Cell Lymphoma; COO: Cell of Origin; ETTL: Enteropathy-Type T-Cell Lymphoma ; HSTCL: Hepatosplenic T-Cell Lymphoma; MHC: Major Histocompatibility Complex; MEITL: Monomorphic Epitheliotropic Intestinal T-Cell Lymphoma; NHL: Non-Hodgkin's Lymphomas; ORR: Overall Recovery Rate; PC-ALCL: Primary Cutaneous Anaplastic Large Cell Lymphoma; PTCL: Peripheral T-cell Lymphomas; PTCL-NOS: Peripheral T-Cell Lymphoma Not Otherwise Specified; SCT: Stem Cell Transplantation; SPLTCL: Subcutaneous Panniculitis-Like T-Cell Lymphoma; TCR: T-Cell Receptor; TME: Tumor Microenvironment

Introduction

As a whole, Peripheral T-Cell Lymphoma (PTCL) represents approximately 6% to 10% of all Non-Hodgkin's Lymphomas (NHL) arising from the different maturation stages of T and NK cells. [1]

Both of these cells are responsible for adaptive and innate immunity and in regard to their origin, clinical behavior and microenvironment, they are quite heterogeneous. Most of the forms of NHL carry a dismal prognosis despite conventional chemotherapy and Stem Cell Transplantation (SCT) efforts and constitute a serious unfulfilled need since only a few of them undergo an indolent course. For emerging perspective therapeutics, a brief description of the T-cell ontogeny and the JAK-STAT signaling pathway involved in the process is essential. The objective of this study was to conduct a review of the normal immune system, signaling pathways and tumor microenvironment in order to understand the heterogeneity of certain entities as well as uncover potential therapeutics.

Literature Review

The review was performed by searching for articles according to the MECIR guidelines and with keywords such as PTCL including each individual entity of PTCL as a keyword. A second search was made using the keywords "signaling pathways" and "tumor microenvironment" in relation to PTCL. Due preference was given to the most recent publications.

*Address for Correspondence: Dr. Srimanta Chandra Misra, Department of Hematology, Troyes General Hospital, Troyes, France; E-mail: misras754@gmail.com

Copyright: © 2023 Misra SC, et al. This is an open-access article distributed under the terms of the creative commons attribution license which permits unrestricted use, distribution and reproduction in any medium, provided the original author and source are credited.

Received: 10-Jul-2023, Manuscript No. JBL-23-105357; Editor assigned: 14-Jul-2023, Pre QC No JBL-23-105357 (PQ); Reviewed: 28-Jul-2023, QC No JBL-23-105357; Revised: 04-Aug-2023, Manuscript No. JBL-23-105357 (R); Published: 11-Aug-2023, DOI: 10.37421/2165-7831.2023.13.303

The international PTCL study performed in 2008, (which was before the 2016 classification revision) found that Peripheral T-cell lymphoma not otherwise specified (PTCL-NOS) constituted most cases (25.9%) followed by Angioimmunoblastic T-cell Lymphoma (AITL) (18.5%), Anaplastic Large Cell Lymphoma (ALCL)(12.5%), Natural Killer T-Cell Lymphoma, (NKTCL), Adult T-Cell Leukemia/ Lymphoma (ATLL), Enteropathy-type T-Cell Lymphoma (ETTL), Primary Cutaneous Anaplastic Large Cell Lymphoma (PC-ALCL), Hepatosplenic T-cell Lymphoma (HSTCL), Subcutaneous Panniculitis-like T-cell Lymphoma (SPLTCL) as well as other rare subtypes (Table 1 and Figure 1) [1].

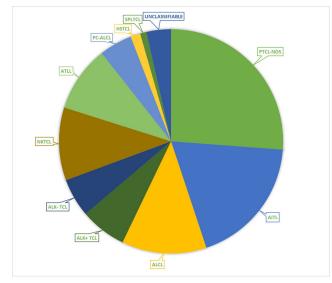

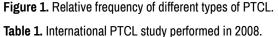

PTCL NOS	PTCL not otherwise specified
AITL	Angio Immunoblastic T Cell Lymphoma
ALCL	Anaplastic Large cell Lymphoma
ALK+TCL	Alk positive T cell Lymphoma
ALK-TCL	Alk negative T cell Lymphoma
NKTCL	NK T Cell Lymphoma
ATLL	Adult T Cell Leukemia/ Lymphoma
PC ALCL	Primary Cutaneous Anaplastic Large Cell Lymphoma
HSTCL	Hepato Splenic T Cell Lymphoma
SPLTCL	Subcutaneous Panniculitis- like T-cell Lymphoma

The pitfalls of cell of origin based classification

Although the ontogeny of lymphoid cells has been better understood in recent years with the Cell of Origin (COO) based classification, the normal counterpart of neoplastic cells cannot be the sole basis of the division. This is because of the immunophenotypic heterogeneity of some of the entities that are found in HSTCL which are derived from either α/β or γ/δ T cells [2].

The tumor microenvironment

The COO based classification generally disregards the Tumor Microenvironment (TME) which could not only endorse a diagnostic and prognostic significance but could also be of therapeutic interest. TME around the Hodgkin Reed Sternberg Cells (HRS Cells) are well studied which are rich in inflammatory and immune infiltrates. TME consists of T Infiltrating Lymphocytes (TILs), Macrophages (M1 and M2), eosinophil and mast cells. Most TILs are CD8 T-cells engaging MHC Class I on tumor cells *via* TCR (T Cell Receptor). The other cells are CD4 cells including T Follicular Helper Cells (TFH), T-regulatory (Treg) and Th17 cells in addition to those of B-cell lineages (including B cell blast and plasma cells). The AITL has an immunological TME consisting of eosinophil, B-cell blast, plasma cells and macrophages [3], whereas PTCL-NOS is characterized by an abundance of mast cells. TH17 cells and the number of Treg are similar in both entities.

Mast cells strongly expressing IL6 might affect a pro-inflammatory environment and mediate a balance between immune regulation and autoimmunity in AITL [4]. Takesi, et al. [5] analyzed the gene expression signatures of tumors and tumor infiltrating immune cells including B-cell, Dendritic Cell (DC), mast, neutrophil, eosinophil, macrophage, natural killer (NK) as well as T-cell subtypes (Th1, Th2, Th17, TFH γ δ T-cell (Tgd), memory T-cell (Tm) and CD8+ T cell) in PTCL-NOS. They found that the cases with B-cell and DC signatures (BD group) showed favorable clinical outcomes, whereas the non-BD group had poorer prognoses. Half of the non-BD cases carry a macrophage signature. The macrophages harbor immune check point molecules such as PD ligands [6].

The immune system

The central lymphoid tissue includes bone marrow and the thymus, whereas the spleen, lymph node mucosa, peripheral blood and the skin constitute the peripheral lymphoid tissue. Both parts orchestrate the innate and adaptive immune system in a coordinated manner andhe innate immune system includes NK cells, $\gamma\delta$ T cells and NK-like T cells that constitute a non-specific, non-memorized primary immune response.

The adaptive immune system is made up of $\alpha\beta$ T cells which leave the thymus and, upon antigenic stimulation, differentiate to CD4⁺ and CD8⁺ effector and memory cells. In fact, CD8⁺ T cells are composed of a α and β chain recognize MHC class I molecules and are responsible for the production of at least two distinct families of cytotoxic granules (perforin and granzyme-like) NK cells. This partly explains the incidence of hemophagocytic lympho-histiocytosis (HLH) in some PTCL. CD4⁺ T cells recognize the MHC Class II molecules on Antigen-Presenting Cells (APC). Th17 cells are subsets of CD4⁺ cells which are linked to diverse inflammatory conditions such as arthritis and Inflammatory Bowel Disease (IBD). Another subset is the Treg Cells (CD4⁺, CD25⁺ and Foxp3) which are responsible for homeostasis and tolerance of the immune system. The CD4 subtype of current interest concerns TFH cells which are located in the Secondary Lymphoid Organs (SLO) such as the tonsils, spleen and lymph nodes. In the T-cell zone of SLO, CD4 T cells are recognized *via* the TCR protein present on the MHC molecule of Dendritic Cells (DC) and thus are committed to TFH lineage expressing Bcl6. At the border of the T and B cell zones, they acquire CXCR5, ICOS PD1 and subsequently migrate to the B cell zone. A fully differentiated TFH expresses a high level of CXCR5 and ICOS PD 1, which helps the formation of Germinal Center (GC) and prompts B cells to produce antibodies.

Concerning the innate immune system, the $\gamma\delta$ T cells are activated in an MHC independent manner and often present a tissue-specific localization in epithelial and mucosal tissues. The NK cells receive inhibitory signals from normal cells expressing MHC Class 1 molecules. Tumor and virally infected cells are ideal prey for NK cells since they ultimately down regulate MHC Class 1 molecules. Being the largest organ of the body, the skin serves as an epithelial barrier consisting of one million T cells containing 1% to 10% of $\gamma\delta$ T cells and the remaining population being $\alpha\beta$ T cells per square centimeter. Vitamin D induces CCR 10 expression on T cells which is responsible for skin homing of T cells [7].

The Intraepithelial T Lymphocytes (T IELs) maintain the epithelial barrier in the gut, which is the largest T cell compartment of the body, and has a ratio of I T IEL per 10 epithelial cells [8]. T IEL homing and retention is accomplished by gut homing molecules such as integrin and CCR 9. Retinoic acid is a key inducer of gut homing molecules. CXCR3 is expressed on activated T cells including CD8⁺ IEL [9]. Lymphomas arising from the innate immune system are predominantly extra nodal, whereas those arising from the adaptive immune system mostly affect adults and are mainly nodal in origin (Figure 2).

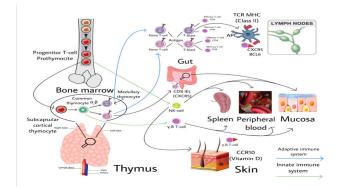

Figure 2. T and NK Cell differentiation and maturation (courtesy of Lucania L).

The JAK-STAT pathway

The JAK-STAT signaling pathway plays a crucial role in T-cell survival, proliferation and differentiation and involves three major proteins: i) cell surface receptors, ii) Janus Kinase, and iii) Signal Transducer and Activators of Transcription (STATs). There are four JAK proteins (JAK1, JAK2, JAK3 and TYK) and seven STAT proteins (STAT 1, STAT 2, STAT 3, STAT 4, STAT 5A, STAT 5B and STAT 6). The binding of various ligands (mainly cytokines) to cell surface receptors leads to phosphorylation of JAKs, which, in turn, phosphorylates STATs to form a dimer that enters the nucleus where it binds to DNA causing transcription of the target gene. Cytokines that signal through receptors containing the common γ Chain (γ C) subunit are pivotal for immune hemostasis. The γ C dependent

cytokines are IL 2, IL 4, IL 7, IL 9, IL 15 and IL 21. Disorders involving γ C/JAK-STAT are identified in most T-cell leukemia-lymphoma [10,11].

What have we learned from the 2016 revision?

The potential changes in PTCL that prompted the 2016 revision mainly included the entities of PTCL-NOS, ALK-negative ALCL, Tcell lymphomas of the GI tract, cutaneous T-cell lymphomas and Epstein-BarrVirus (EBV)-positive NK/T Cell neoplasm. The T-cell lymphomas of TFH origin not meeting the criteria of AITL are grouped under Nodal T-cell Lymphoma with TFH phenotypes being displaced from PTCL-NOS. Follicular T-cell lymphoma is a new provisional entity with a TFH phenotype and follicular involvement patterns. The ALK-negative ALCL has been upgraded to a definite entity and the genetic subgroup involving DUSP-IRF4 has been recognized with a favorable outcome. Moreover, Breast Implant Associated Lymphoma ALCL (BIA ALCL) has become a provisional entity. The nomenclature "EATL" is now restricted to what was previously known as EATL 1 (associated with Celiac Disease (CD)) and the previous EATL II (non-associated with CD) is now known as MEITL, Additionally, Indolent T Lymphoproliferative Disorder (TLPD) of the GI Tract has become a provisional entity. Primary cutaneous CD4-positive small/medium TLPD is no longer considered as a lymphoma because of its indolent behavior. Primary cutaneous acral CD8-positive T-cell lymphoma is also a provisional entity. Because of the aggressive behavior, Childhood Systemic EBV-positive T-cell lymphoma has ceased to be considered as a lymphoproliferative disorder [12,13].

Entities of PTCL with Recent Advances

T-PLL is a rare, mature, post thymic T-cell tumor which shows a refractory behavior towards CHOP (Cyclophosphamide, Hydroxydaunorubicin. Oncoven and Prednisone/Prednisolone) therapy. The current treatment of alemtuzumab followed by Allo HSCT produces a 4-year PFS of 30% and 4-year OS of 42%. However, only 30% to 50% of patients are eligible for HSCT [14]. Mutations in JAK3 and STAT 5B as well as in JAK1 have been documented in a few cases. It is probable that CAR T could target the constant region of the TCR B chain. This concept was recently hypothesized by Wahnschaffe and Herling [15]. CCR 7 is expressed in most of T-PLL indicating that the anti-CCR monoclonal antibody needs further trials.

T-cell LGL arises from the CD8⁺ alpha beta cell which has an indolent course. A constitutive activation of STAT 3 accompanied by STAT 3 gain of function is found in 40% to 70% of all cases [16]. Immunosuppressors are the first-line therapy followed mostly by purine analogs as a second-line therapy. Rituximab is used in patients with Rheumatoid Arthritis and LGL. Even splenectomy in refractory cytopenia in T-LGL confers a sustained response in 56% of cases [17]. The chronic lymphoproliferative disorder of NK cells arises from mature NK cells and mostly involves the STAT 3 and JAK3 mutations [18]. It is an indolent disease treated with single-agent immunosuppressor.

Aggressive NK cell leukemia arises from activated NK cells. Although rare, it carries a grave prognosis and is often present with DIC and hemophagocytic syndrome. EBV-positive cases are positive for EBER and negative for LMP suggesting a Type I latency [19]. Activation mutations in STAT 5B, STAT 3, JAK3 are found along and within the signaling pathways such as AKT and NF kappa B. Although there is no consensus on management, L asparaginasebased treatment followed by Allo SCT is the treatment of choice [20].

Childhood EBV T cell lymphoma arises from a cytotoxic CD8+ T cell or activated CD4+ T cell. LMP1 prohibits apoptosis by upregulation of Bcl2 and activation of the NFKP pathway. R CHOP remains the treatment of choice, whereas Allo SCT is a limited option of toxicity Hydroa vacciniformebecause its [21]. like lymphoproliferative disorder occurs mainly in Latin American and Asian countries and emanates from chronic active EBV infection to affect skin-homing T or NK cells. The management of this disorder depends on its stage and consists of either immunosuppressive therapy/immunomodulators alone or systemic NHL therapy [22].

Adult T-cell leukemia/lymphoma is caused by HTLV-1 (most probably originating from regulatory T cell (Treg) cells (CD4⁺, CD25⁺, FoxP3)). The majority of patients with ATLL harbor mutations in TCR/NFKB activation pathways.

There are four different types of presentations: acute, lymphomatous, chronic and smoldering. ATLL cells show high expression of chemokine receptors such as CCR4 and CCR7 which are involved in the migration and infiltration of lymphoid organs and skin. The expression of PD-L1 in ATLL cells has been correlated with poor prognoses. Dose-adjusted EPOCH with maintenance with Ziduvudine yields 58% of ORR, while dose-adjusted EPOCH with Raltegravir and Bortezomib has an ORR of 67% [23]. Mogomulizumab (an anti-CCR antibody) is approved in Japan for relapsed/refractory patients [23]. In a phase II study, Linolidamide had an ORR of 42% [24].

Extranodal NK-/T-cell lymphoma (nasal type) originates from NK or $\gamma\delta$ T cells which both express CD 56. EBV plays an etiological role. The growth is supported by activation of the JAK/STAT pathway (STAT 3 STAT 5B JAK3 and PTPRK) [25]. The mutation of the cell surface receptor is detected in more than half of the patients and p53 mutation is seen in 20 to 50% of patients. Nevertheless, the gene mutations related to epigenetic modification are found in NKTCL including genes associated with histone methylation (KMT2D), histone acetylation (EP300), histone deubiquitylation (ASXL3) and chromatin remodeling (ARID1A) [26].

Chemoradiotherapy is the main management strategy using L asparaginase-containing regimens such as SMILE (dexamethasone, methotrexate, ifosfamide, l-asparaginase, and etoposide). The anti-CCR antibody, Mogomulizumab and/or checkpoint inhibitors might be potential therapeutics in the future [27].

The most recent revision of the PTCL classification distinguishes Enteropathy-Associated T-cell Lymphoma (EATL) arising from de novo or refractory celiac disease (previously known as EATL 1) or from Monomorphic Epitheliotropic Intestinal T-cell Lymphoma (MEITL) which was previously known as EATL 2 [27,28]. The cell of origin is the small intestine cytotoxic intraepithelial TCR $\alpha\beta^+$ T cell and also the TCR $\gamma\delta^+$ T cell in some limited cases. JAK 1 and STAT 3 mutations have been described in refractory celiac disease. Due to poor prognosis and an aggressive course, combination chemotherapy with ASCT is the treatment of choice [29].

MEITL is a provisional entity originating from $\gamma\delta$ T cells or, more rarely, from $\alpha\beta^{+}$ intraepithelial T cells which are mostly CD30⁺ negative

negative and frequently involves the jejunum. Combination chemotherapy with ASCT is the treatment of choice; however, CHOP is insufficient to induce remission [30]. Recurrent alterations in SETD2 are characteristics of MEITL and are detected in >90% of patients [31]. Additional mutations involving epigenetic regulators like EZH2 are also found. The important driver mutations are STAT 5B and JAK3, and the STAT 5 inhibitor, Pimozide, merits a clinical trial in refractory situations [32].

The Indolent T-cell lymphoproliferative disorder of the GI tract originates from mature peripheral CD4⁺/CD8⁺ T cells. The STAT 3 mutation is absent and EBER is negative. This has an indolent course and radiotherapy is the preferred option [33,34].

Hepatosplenic T-cell Lymphoma is a rare neoplasm arising mainly from non-activated cytotoxic $\gamma\delta$ T cells and, in a few cases, from α/β T cells. They express cytotoxic markers such as T1A1 and granzyme M. The symptoms include hepatosplenomegaly and cytopenia, which are sometimes associated with hemophagocytic syndrome. In addition to the frequent mutations in chromatin modifier genes, Next-Generation Sequencing (NGS) reveals genetic alteration in the JAK/STAT pathway (STAT 3 and STAT 5B), epigenetic regulation and in the P3K signaling pathway. Two single-institution studies reported poor results with CHOP or CHOP-like regimens [35,36]. Following an initial response, SCT is promising. Furthermore, ifosfamide/cytarabinebased regimens are used for salvage therapy if CHOP-like regimens are used as first-line treatments. Alemtuzumab may have efficacy in relapses or in association with cladribine. To date, the best approach seems to be a Hyper CVAD-like regimen followed by SCT [37]. Subcutaneous Panniculitis-like T-cell Lymphoma is a rare primary cutaneous T-cell lymphoma of mature cytotoxic CD8 T cells. Immunosuppressive agents are considered as first-line treatments [38]. There are recent reports about lenalidomide as well as chidamide that offer long-term remission [39].

Mycosis Fungoides (MF) and Sézary Syndrome (SS) constitute 75% of the cases of Cutaneous T-cell Lymphoma (CTCL). MF is a low-grade cutaneous lymphoma arising from skin-homing CD4+ T cells, whereas SS arises from skin-homing central memory T cells. The recurrently affected genes in MF/SS include TP 53, STAT DNMT3A. In the early stage, skin directed 5B and immunosuppressive therapy is employed [40] and with the aggressive form, polychemotherapy is used [41]. Recently, targeted therapies have shown promising results. Brentuximab Vedotin approved for CD30+ (BV) has been cutaneous T-cell lymphoma. Magamulizumab has shown more significant ORR and PFS than Vorinostat [42]. Alemtuzumab shows an ORR of 55% when used in the erythematous form of MF/SS [43]. Nonmyeloablative HSCT for CTCL has 46% OS at five years [44].

Primary cutaneous CD30+ T-cell lymphoproliferative disorders issuing from activated skin-homing T cells is the second most common cutaneous lymphoma and consists of subtypes such as Lymphomatoid papulosis, Primary cutaneous anaplastic large cell lymphoma and borderline lesions. The former has an excellent prognosis, whereas the latter has a poorer one. The anti CD30, Brentuximab Vedotin (BV), is a therapeutic target [45-47].

Primary cutaneous $\gamma\delta$ T-cell lymphoma develops from mature and activated $\gamma\delta$ T-cells with cytotoxic phenotypes. Daniels, et al. identified 20 driver mutations including STAT 3 STAT 5B and other

mutations in MAPK signaling. K-RAS is most frequently mutated [48]. Due to the resistance towards chemotherapy and radiotherapy, no standard treatment is defined. However, the CHOEP and BV CHP merit mention. There are case reports concerning the activity of BV Gemcitabine [49].

Primary cutaneous CD8+aggressive epidermotropic cytotoxic Tcell lymphoma arises from skin-homing CD8⁺ T cells. The conventional multi-agent chemotherapy treatment has an unsatisfactory patient's outcome. In these cases, HSCT is the treatment of choice [50]. Primary cutaneous acral CD8⁺ T-cell lymphoma is a slow-growing lesion amenable to local excision or topical steroids. Interferon and PUVA therapy is used for multifocal diseases [51]. Primary cutaneous CD4⁺ small/medium T-cell lymphoproliferative disorder has an indolent behavior with uncertain malignant potential. Arising from skin homing CD4⁺ cells with TFH features, excision or local radiotherapy are almost always curative [52].

Peripheral T-cell lymphoma NOS represents highly heterogeneous post thymic T-cell neoplasm and accounts for 35% of PTCL cases in the western world. It has a clonal TCR arrangement and an aberrant T-cell phenotype with a loss of CD5⁺ and CD7⁺. It also has a clonal T-Cell Receptor (TCR) gene rearrangement [53]. The Anthracycline-based combination regimen followed by ASCT is the treatment of choice [54]. The molecular landscape of PTCL-NOS reveals frequent mutations in the different epigenetic regulators and the genes involved in NF- κ B and TCR signaling pathways. Amador, et al. proposed an algorithm for molecular sub-classification of PTCL [54,55]. GATA 3 and PTCL TBX 21 with distinct oncogenic pathways and prognoses represent 33% and 49% of PTCL-NOS, respectively. GATA 3 is a regulator of TH 2 differentiation and has an outcome inferior to that of PTCL TBX 21 subtypes. TBX 21 is a master regulator of TH1 cells.

Angioimmunoblastic T-cell Lymphoma (AITL) is the second most common type of PTCL stemming from T Follicular Helper Cells (TFH). It has drawn recent attention because of its TFH markers and recurrent mutations that affect epigenetic regulators such as TET2, DNMT3A, and IDH2. The 2016 WHO revision requires detection of two or three out of seven antigens (CD10, BCL6, PD1, CXCL13, CXCR5, ICOS, and SAP) to ascertain the origin of TFH. The understanding of TFH function in the formation and reaction in GC explains the immunological abnormalities encountered in AITL. In addition, there are recurrent mutations in TET2, DNMT3A, IDH2 and RHOA in 80%, 20%-40%, 20%-30% and 50% to 70% of cases, respectively [56]. This heterozygous, missense RHOA G17V mutation, which is highly specific to AITL, can coexist with mutations of epigenetic regulators and carries a relatively worse prognosis. The lymphomagenesis of AITL downstream of AITL depends upon the ICOS/PI3K/mTOR signaling pathway. The VAV1 mutation is found in 1% of PTCL cases and is mutually exclusive with RHOA mutation. A recurrent activating mutation in CD28+, a costimulatory molecule of T Cell Receptor (TCR), has been described in AITL [57].

The findings of de Leval, et al. strongly contributed to the fact that TFH cells are the normal counterpart of AITL, and suggest that the AITL spectrum may be wider than suspected, since a subset of CD30(-) PTCLs-U (peripheral T-cell lymphoma unspecified) may derive from or can be related to AITL [58]. However, the CHOP

(cyclophosphamide, doxorubicin, vincristine, and regimen and consideration for autologous Stem-Cell Transplant (SCT) remains the current frontline approach [59].

In AITL, EBV+ B cells are found in the majority of cases that might undergo clonal expansion of B cells giving rise to DLBCL [60]. In AITL, the adjunction of Rituximab in standard CHOP-based therapy yields a response rate of 80% as found in one Phase 2 trial [61]. Because of mutations in epigenetic regulators, hypomethylators such as oral Azacytidine and Romidepsin do hold some promise [62]. The response to PD1/PDL 1 inhibitors and the multikinase inhibitor, Dasatinib, merits future trials [63].

Follicular T-cell lymphoma and Nodal peripheral T-cell lymphoma with TFH phenotype share the same origin and gene expression as AITL with the difference being that the former presents with the absence of proliferative vessels or EBV positive immune-blasts and the latter shows diffuse infiltration without polymorphic inflammatory background [64].

Anaplastic large-cell lymphoma could be either ALK+ or ALK-ALK-positive cases have a better prognosis. ALCL arises from activated cytotoxic T cells. In ALK-negative cases, the molecular events such as DUSP22 and TP 63 affect survival [65]. The former carries a favorable prognosis, whereas TP 63 has an unfavorable one. Frequent activating mutations in JAK 1 and STAT 3 have been identified in ALK-negative ALCL.

ALK translocations results in the activation of JAK/STAT and in PI3K signaling pathways. The activation of STAT 3 has been shown to be a requirement for the maintenance of the transformed phenotype in ALK+ALCL. Therefore, STAT 3 seems to be the common mechanism of malignant transformation, irrespective of any ALK status [66].

Multiagent CHOP-like chemotherapy remains a standard of care for newly diagnosed ALCL patients treated with curative intent and provide a chance of cure for the majority of ALK-positive ALCL patients, and at least half of the ALK-negative ALCL patients [58]. Brentuximab/Vedotin could be an option in refractory patients or as first-line strategies for frail patients [67]. BV-CHP needs to be assessed as a front-line treatment. Successful treatment with Crizotinib (an ALK inhibitor approved for Non-Small Cell Lung Cancer) has been reported [68].

Lastly, the provisional category of Breast Implant-associated Anaplastic Large-cell Lymphoma (BIA ALCL), which has for a longtime been considered as a subtype of ALCL, is associated with prolonged exposure to breast implant(s). The frequency varies from 1 in 500,000 to 1 in 3 million even though there are over 10 million patients worldwide with breast implants. This ALK-negative CD30positive ALCL mostly presents itself in the form of localized disease and surgical excision is crucial. ALCL-based management is mandated in advanced disease cases [69].

Recent Issues in Optimal Management and Future Direction

Despite the heterogeneity, the treatment paradigm for common PTCLs such as PTCL-NOS, AILD and ALK-negative ALCL is CHOPbased chemotherapy followed by upfront consolidation with ASCT in first remission subsequently yielding place to Allo HSCT and/or targeted therapy. The above entities account for 60% of all PTCL cases [70].

It is worth noting that the NLG-T-01 study by Wulf, et al. which involved an induction regimen of six cycles of CHOEP (cyclophosphamide, doxo-rubicin, vincristine, etoposide and prednisone), with the omission of etoposide in patients above 60 years of age, in complete or partial remission, patients had undergone consolidation with HDT (High dose chemotherapy) and ASCT. The consolidated 5-year overall and Progression-Free Survival (PFS) were 51% and 44% respectively and the best results were obtained in ALK-negative ALCL [71].

The optimal first-line therapy for T PLL and aggressive NK cell leukemia is based on Allo HSCT, whereas chemo-radiotherapy is the current form of management for extranodal NK/T cell lymphoma. Immunosuppressive therapy is the mainstay of LGL management. The beginning of a new era in PTCL management mandates further refinement of CHOP-based therapy.

The ECHELON 2 study favors BV-CHP over CHOP in first-line treatment for ALCL and other CD30-positive lymphomas [72]. In this 5-year update of ECHELON-2, frontline treatment of patients with PTCL with A+CHP continues to provide clinically meaningful improvements in PFS and OS versus CHOP, with a rather manageable safety profile including continued resolution or improvement of peripheral neuropathy.

In an open-label, randomized, Phase 3 trial of 116 PTCL patients aged 61 to 80 years old, Alemtuzumab added to CHOP increased response rates but did not improve survival due to treatment-related toxicity [73]. Schmitz, et al. compared upfront ASCT and HSCT following four cycles of CHOEP and one cycle of DHAP [74]. After a median follow-up of 42 months, the 3-year EFS after HSCT was 43% compared to 38% after ASCT. Overall survival at three years was 57% versus 70% after allo- and auto-SCT, respectively. Not only is the graft versus lymphoma effect counterbalanced by Treatment-Related Mortality (TRM) (which was 31%), the time interval between the last course of CHOEP and HSCT was 70 days. However, it was also detrimental for those patients.

Haploidentical HSCT together with improved prevention, infection management, GVHD and SOS could be other options. PCTL progression during chemotherapy is quite common. As suggested in this study, limiting chemotherapy to two to three cycles followed by immediate HSCT could be another option [74]. In the phase 3 study conducted by Lysa, the combination of CHOP plus Romidepsin could not be proven to provide therapeutic progress in the standard of care for first line treatment of patients with PTCL [75].

Recurring mutations in genes driving genome methylation is common across the major subtypes of the disease. Also, the murine models predicated on TET2 deletions produce follicular T-helper cell subtypes of PTCL including angioimmunoblastic T-cell lymphoma. Nevertheless, histone deacetylase inhibitors have unique activity in PTCL with FDA approval for relapsed/refractory cases of PTCL [76].

In the Phase 2 BELIEF study, the HDAC inhibitor, Belinostat, was promising in refractory/relapse settings of PTCL. The median progression-free and overall survival times were 1.6 and 7.9 months, respectively. In 12 patients, it bridged to HSCT. This led to its approval in the USA [77]. Sawas, et al. reported a rapid and durablge

response induced by a single agent, Belinostat, in relapsed/ refractory AITL. At the end of the study, 37% of patients had ongoing responses at two years [78].

An interesting recent observation by Ghione, et al. with histone deacetylase inhibitors revealed Overall Response Rate (ORR) was 56.5% in TFH and 29.4% in non-TFH phenotype relapsed/refractory patients. The TFH phenotype could be an independent predictor of response to HDAC inhibitors [79].

In a phase 1b trial by Falchi, et al. a combination of oral azacytidine and romidepsin induced high response rates and prolonged remissions in PTCL patients, particularly those with TFH phenotype due to mutations involving DNA methylation and histone deacetylation [80].

Targeting the microenvironmental immune cells could open a new horizon and also dictate the clinical outcome of PTCL [81]. The Anti PD1 holds promise and Anti CCR4 antibody, Mogamulizumab, has been approved for MF/SS syndrome by the FDA following phase 3 MAVORIC trial [82]. Preliminary clinical data suggest that a triple combination of pembrolizumab, decitabine and pralatrexate on an epigenetic backbone is safe and has also demonstrated encouraging responses in patients with PTCL and CTCL [83].

As for HSCT which could be offered to fit patients following progression after ASCT, TRM still limits the efficacy. Effective prevention control, GVHD, infection and Sinusoidal Obstruction Syndrome (SOS) require therapeutic progress in the future. Further research on inhibiting the gut and skin-homing molecules might provide methods to alleviate acute GVHD [84].

Cerdulatinib, a small molecule inhibitor of SYK and JAK1, JAK3 and TYK2 is well tolerated and capable of generating durable, complete responses in heavily pre-treated PTCL as shown in a preliminary phase 2 study by Horwitz, et al. [85].

Conclusion

Finally, the inhibition of STAT 5 could be a promising approach for PTCL. A better understanding of Pimozide and related molecules might pave the way for inducing apoptosis in STAT 5 induced PTCL. Fulfilling the current unmet needs in PTCL require optimization of the intensity and number of courses of chemotherapy in first-line treatment, choosing the right strategy of intensification such as ASCT versus improved HSCT and lastly, tailoring the salvage treatment within the currently available options including HSCT, chemo-immunotherapy and targeted therapy. Further knowledge would pave a better future of management of PTCL.

Acknowledgments

The authors would like to thank Dr. Stephane Sanchez, the clinical research director, for his technical help and Lucio Lucania for the figures. The authors would also like to thank AcaciaTools for their editing and writing services.

Conflict of Interest

The authors declare no conflict of interest.

References

- Intlekofer, Andrew M and Anas Younes. "From Empiric to Mechanism-Based Therapy for Peripheral T Cell Lymphoma." Int J Hematol 99(2014): 249-262.
- Elaine, Jaffe, Nancy Lee Harris, Harald Stein and Peter G Isaacson. "Classification of Lymphoid Neoplasms: The Microscope as a Tool for Disease Discovery ." Blood 112(2008): 4384-99.
- Sergiu, Pasca, Ancuta Jurj and Daniela Matei. "Angioimmunoblastic T Cell Lymphoma Microenvironment ." Cancer Biol Ther 1 (2020): 11-13.
- Giorgia Paolo Claudio, Tripodo, Gri, Pier Piccaluga and Barbara Frossi, et al. "Mast Cells and Th17 Cells Contribute the Lymphoma-Associated Pro-Inflammatory to Microenvironment of Angioimmunoblastic T-Cell Lymphoma ." Am J Pathol1 77(2010): 792-802.
- Takeshi, Sugio, Kohta Miyawaki, Koji Kato and Kensuke Sasaki, et al. "Microenvironmental Immune Cell Signatures Dictate Clinical Outcomes for PTCL-NOS." *Blood Adv* 2(2018): 2242-52.
- 6. Alexander, Neuwelt, Taha Al-Juhaishi, Eduardo Davila and Bradley Haverkos. "Enhancing Antitumor Immunity Through Checkpoint Blockade Strategy Therapeutic as а T-Cell Lymphomas." Blood Advances 4(2020): 4256-66.
- 7. Michelle, Cruz, Alani Diamond, Astrid Russell and Julie Marie Jameson. "Human $\alpha\beta$ and $\gamma\delta$ T Cells in Skin Immunity and Disease." Frontiers in Immunology 9(2018): 1304.
- Maud, Vandereyken, Olivia James and Mahima Swamy. "Mechanisms of Activation of Innate-like Intraepithelial T Lymphocytes ." Mucosal Immunol 13(2020): 721-731.
- Sumida, Hayakazu. "Dynamics and Clinical Significance of Intestinal Intraepithelial Lymphocytes ." Immunol Med 42(2019): 117-123.
- Jing 10. Waldmann. Thomas Chen. "Disorders and of the JAK/STAT Pathway in Т Cell Lymphoma Pathogenesis: Implications for Immunotherapy Annu Rev Immunol 35(2017): 533-550.
- Willem, Overwijk and Kimberly Schluns. "Functions of γC Cytokines in Immune Homeostasis: Current and Potential Clinical Applications ." Clin Immunol 132(2009): 153-165.
- Steven, Swerdlow, Elias Campo, Stefano A Pileri and Nancy Lee Harris, et al. "The 2016 Revision of the World Health Organization Classification of Lymphoid Neoplasms." *Blood* 127(2016): 2375-2390.
- Manli. Jiang. Andrew Т Nora Bennani and 13. Feldman. "Lymphoma Classification T-cell Update: Lymphomas, Hodgkin Lymphomas, and Histiocytic/Dendritic Cell Neoplasms." Expert Rev Hematol 10(2017): 239-249.
- Till, Braun, Jana von Jan, Linus Wahnschaffe and Marco Herling. "Advances and Perspectives in the Treatment of T-PLL." Curr Hematol Malig Rep 15(2020): 113-124.
- 15. Wahnschaffe, Linus and Marco Herling. "Hijacking the Pathway: Perspectives in the Treatment of Mature T-cell Leukemias." *HemaSphere* 5(2021): e573.
- Moignet, Aline and Thierry Lamy. "Latest Advances in the Diagnosis and Treatment of Large Granular Lymphocytic Leukemia." Am Soc Clin Oncol Educ Book 38(2018): 616-25.
- Steven and 17. Vivek, Subbiah, Aaron D Viny, Rosenblatt Brad Pohlman. "Outcomes of Splenectomy T-cell Large in Granular Lymphocyte Leukemia Splenomegaly with and Cytopenia." Exp Hema-tol 36(2008): 1078-1083.
- Habibe, Kurt, Jeffrey L Jorgensen, Hesham M Amin and Keyur P Patel, et al. "Chronic Lymphoproliferative Disorder of NK-Cells: A Single-Institution Review with Emphasis on Relative Utility of Multimodality Diagnostic Tools." Eur J Haematol 100(2018): 444-454.
- Siba, El Hussein, L Jeffrey Medeiros and Joseph D Khoury. "Aggressive NK Cell Leukemia: Current State of the Art." *Cancers* 12 (2020).

- Mehdi, Hamadani, Abraham S. Kanate, Alyssa DiGilio and Kwang Woo Ahn, et al. "Allogeneic Hematopoietic Cell Trans-plantation for Aggressive NK Cell Leukemia. A Center for International Blood and Marrow Transplant Research Analysis." *Biol. Blood Marrow Transplant* 23(2017): 853-856.
- Xiaofang, Xiao, Haiwen Huang, Xiao Ma and Wei Liu, et al. "Successful Management of a Case of Systemic Epstein Barr-Virus-Positive T-Cell Lymphoma of Childhood. Int J Clin Exp Med 10(2017): 7261-7265.
- Guo, Na, et al. "Clinicopathological Categorization of Hydroa Vacciniforme Like Lymphoproliferative Disorder: An Analysis of Prognostic Implications and Treatment Based on 19 Cases." *Diagn Pathol* 14(2019): 82.
- Pedro, Dantas Oliveira, Lourdes Farre and Achiléa Lisboa Bittencourt. "Adult T-Cell Leukemia/Lymphoma." *Rev Assoc Med Bras* 13(2017): 487-492.
- Takashi, Ishida, Hiroshi Fujiwara, Kisato Nosaka and Naoya Taira, et al. "Multicenter Phase II Study of lenalidomide in Relapsed or Recurrent Adult T-Cell Leukemia/Lymphoma: ATLL-002." J Clin On-col 34(2016): 4086-4093.
- Yasuaki, Harabuchi, Miki Takahara, Kan Kishibe and Toshihiro Nagato, et al. "Extranodal Natural Killer/T-Cell Lymphoma, Nasal Type: Basic Science and Clinical Progress." Front Pediatr 7(2019): 141.
- Seungkyu, Choi, Jai Hyang Go, Eun Kyung Kim and Hojung Lee, et al. "Mutational Analysis of Extranodal NK/T-Cell Lymphoma Using Targeted Sequencing with a Comprehensive Cancer Panel." *Genomics Inform* 14(2016): 78-84.
- 27. Chander, Udit. "Pathogenesis of Enteropathy-Associated T Cell Lymphoma." *Curr Hematol Malig Rep* 13(2018): 308-317.
- 28. Ondrejka, Sarah and Deepa Jagadeesh. "Enteropathy-Associated T-Cell Lymphoma." *Curr Hematol Malig Rep* 11(2016): 504-513.
- Zakiah, Al Somali, Mehdi Hamadani, Mohamed Kharfan-Dabaja and Ana Sureda, et al. "Enteropathy-Associated T Cell Lymphoma." Curr Hematol Malig Rep 16(2021): 140-147.
- Jun, Ho Yi, Gyeong-Won Lee, Young Rok Do and Hye Ra Jung, et al. "Multicenter Retrospective Analysis of the Clinicopathologic Features of Monomorphic Epitheliotropic Intestinal T-Cell Lymphoma." Ann Hematol 98(2019): 2541-2550.
- Annalisa, Roberti, Maria Pamela Dobay, Bettina Bisig and David Vallois, et al. "Type II Enteropathy-Associated T-Cell Lymphoma Features a Unique Genomic Profile with Highly Recurrent SETD2 Alterations." Nat Commun 7(2016): 12602.
- Huang, Dachuan, et al. "Whole-Genome Sequencing Reveals Potent Therapeutic Strategy for Monomorphic Epitheliotropic Intestinal T-Cell Lymphoma." Blood Adv 4(2020): 4769-4774.
- Mika, Kohri, Kunihiro Tsukasaki, Yu Akuzawa and Ken Tanae, et al. "Peripheral T-Cell Lymphoma with Gastrointestinal Involvement and Indolent T-Lymphoproliferative Disorders of the Gastrointestinal Tract." Leuk Res 91(2020): 106336.
- Can, Kucuk, Li Wei and Hua You. "Indolent T-Cell Lymphoproliferative Disease of the GI Tract: Insights for Better Diagnosis, Prognosis, and Appropriate Therapy." Frontiers in Oncology 10(2020): 1276.
- Falchook GS, Vega F, Dang NH, et al. "Hepatosplenic Gamma-Delta T-Cell Lymphoma: Clinicopathological Features and Treatment." Ann Oncol 20(2009): 1080-1085.
- Karim, Belhadj, Felix Reyes, Jean-Pierre Farcet and Herve Tilly, et al. "Hepatosplenic Gammadelta T-Cell Lymphoma is a Rare Clinicopathologic Entity with Poor Outcome: Report on a Series of 21 Patients." Blood 102(2003): 4261-4269.
- Barbara, Pro, Pamela Allen and Amir Behdad. "Hepatosplenic T-Cell Lymphoma: A Rare but Challenging Entity." *Blood* 136(2020): 2018-2026.
- Ingrid, López-Lerma, Yeray Peñate, Fernando Gallardo and Rosa M Martí, et al. "Subcutaneous Panniculitis-like T-Cell Lymphoma: Clinical Features, Therapeutic Approach, and Outcome in a Case Series of 16 Patient." J Am Acad Dermatol 79(2018)892-898.
- Li, Liangliang, et al. "Chidamide Induces Long-Term Remission in Rare Subcutaneous Panniculitis-Like T-Cell Lymphoma: An Unusual Case Report and Literature Review." Int J Immunopathol Pharmacol 35(2021): 35:20587384211009342.
- Daphné, Denis, Nathalie Beneton, Kamel Laribi and Hervé Maillard. "Management of Mycosis Fungoides-Type Cutaneous T-Cell Lymphoma

(MF-CTCL): Focus on Chlormethine Gel." Cancer Manag Res 11(2019): 2241-2251.

- 41. Larocca, Cecilia and Thomas Kupper. "Mycosis Fungoides and Sézary Syndrome." Hematol Oncol Clin North Am 33(2019): 103-120.
- 42. Fujii, Kazuyasu. "New Therapies and Immunological Findings in Cutaneous T-Cell Lymphoma." *Front Oncol* 8 (2018): 198.
- Jeanette, Lundin, Hans Hagberg, Roland Repp and Eva Cavallin-43. Ståhl, et al. "Phase 2 Study of Alemtuzumab (Anti-CD52 Monoclonal
- Antibody) in Patients with Advanced Mycosis Fungoides/Sezary Syndrome." *Blood* 101(2003): 4267-4272.
 44. Rafael, Duarte, Ariane Boumendil, Francesco Onida and Ian Gabriel,
- 44. Ratee, Duarte, Anale Bounfertun, Plancesco Onida and fan Gabrier, et al. "Long-Term Outcome of Allogeneic Hematopoietic Cell Transplantation for Patients with Mycosis Fungoides and Sezary Syndrome: A European Society for Blood and Marrow Transplantation Lymphoma Working Party Extended Analysis." J Clin Oncol 32(2014): 3347-3348.
- Cosimo, Di Raimondo, Vishwas Parekh, Joo Y Song and Steven T Rosen, et al. "Primary Cutaneous CD30+ Lymphoproliferative Disorders: A Comprehensive Review". Curr Hematol Malig Rep 15(2020): 333-342.
- 46. Cristiane, Rúbia Ferreira, Shuchun Zhao, José Antonio Sanches and Denis Miyashiro, et al. "Clinicopathologic and Microenvironmental Analysis of Primary Cutaneous CD30-Positive Lymphoproliferative Disorders: A 26 Year Experience from an Academic Medical Center in Brazil." Diagn Patho I14(2019): 115.
- 47. Saritha, Kartan, William T Johnson, Kelsey Sokol and Onder Alpdogan, et al. "The Spectrum of CD30⁺ T Cell Lymphoproliferative Disorders in the Skin." *Chin Clin Onco* 18(2019): 3.
- Jay, Daniels, Peter G Doukas, Maria E Martinez Escala and Kimberly G Ringbloom, et al. "Cellular Origins and Genetic Landscape of Cutaneous Gamma Delta T Cell Lymphomas." Nat Commun 11(2020): 1806.
- Sophie, Voruz, Laurence de Leval and Anne Cairoli. "Successful Salvage Therapy for Refractory Primary Cutaneous Gamma-Delta T-Cell Lymphoma with a Combination of Brentuximab Vedotin and Gemcitabine." Exp Hematol Oncol 10(2021): 32.
- Joan, Guitart, M Estela Martinez-Escala, Antonio Subtil and Madeleine Duvic, et al. "Primary Cutaneous Aggressive Epidermotropic Cytotoxic T-Cell Lymphomas: Reappraisal of a Provisional Entity in the 2016 WHO Classification of Cutaneous Lymphomas." Mod Pathol 30(2017): 761-772.
- Vivian, Hathuc, Alexandra C Hristov and Lauren B Smith. "Primary Cutaneous Acral CD8⁺ T-Cell Lymphoma." Arch Pathol Lab Med 141(2017): 1469-1475.
- Alejandro, Gru, Mark R Wickn and Mary Eid. "Primary Cutaneous CD4* Small/Medium T-Cell Lymphoproliferative Disorder-Clinical and Histopathologic Features, Differential Diagnosis, and Treatment." Semin Cutan Med Surg 37(2018): 39-48.
- Adetokunbo, Oluwasanjo, Saritha Kartan, William Johnson and Onder Alpdogan, et al. "Peripheral T-Cell Lymphoma, Not Otherwise Specified (PTCL-NOS)." Cancer Treat Res 176(2019): 83-98.
- 54. Catalina, Amador, Timothy Greiner, Tayla Heavican and Lynette Smith, et al. "Reproducing the Molecular Subclassification of Peripheral T-Cell Lymphoma-NOS by Immunohistochemistry." Blood 134(2019): 2159-2170.
- Chiba, Shigeru and Mamiko Sakata-Yanagimoto. "Advances in Understanding of Angioimmunoblastic T-Cell Lymphoma." Leukemia 34(2020): 2592-606.
- Joseph, Rohr, Shuangping Guo, Jiandong Huo and Alyssa Bouska, et al. "Recurrent activating mutations of CD28⁺ in peripheral *T*cell lymphoma s." *Leukemia* 30(2016): 1062-1070.
- 57. Laurence, de Leval, David S Rickman, Caroline Thielen and Aurélien de Reynies, et al. The Gene Expression Profile of Nodal Peripheral T-Cell Lymphoma Demonstrates a Molecular Link Between Angi-Oimunoblastic T-Cell Lymphoma (AITL) and Follicular Helper T (TFH) Cells Blood 1(2007): 4952-4963.

- Alison, Moskowitz. "Practical Treatment Approach for Angioimmunoblastic T-Cell Lymphoma." J Oncol Pract1 5(2019): 137-143.
- Nobuko, Suefuji, Daisuke Niino, Fumiko Arakawa and Kennosuke Karube, et al. "Clinicopathological Analysis of a Composite Lymphoma Containing both T- and B-Cell Lymphomas." *Pathol Int* 62(2012): 690-698.
- Marie, Hélène Delfau-Larue, Laurence de Leval, Bertrand Joly and Anne Plonquet, et al. "Targeting Intratumoral B Cells with Rituximab in Addition to CHOP in Angioimmunoblastic T-Cell Lymphoma. A Clinicobiological Study of the GELA." Haematologica 97 (2012): 1594-1602.
- Shigeru, Chiba and Mamiko Sakata-Yanagimoto. "Advances in Understanding of Angioim-Munoblastic T-Cell Lymphoma." Leukemia 34(2020): 2592-2606.
- Tranm, Nguyen, Mamiko Sakata-Yanagimoto, Manabu Fujisawa and Sharna Tanzima Nuhat, et al. "Dasatinib is an Effective Treatment for Angioimmunoblastic T-Cell Lymphoma." Cancer Res 80(2020): 1875-1884.
- Basma, Basha, Sandra C Bryant, Karen Rech and Andrew Feldman, et al. "Application of a 5 Marker Panel to the Routine Diagnosis of Peripheral T-Cell Lymphoma With T-Follicular Helper Phenotype." Am J Surg Pathol 43(2019): 1282-1290.
- Shustov, Andrei and Lorinda Soma. "Anaplastic Large Cell Lymphoma: Contemporary Concepts and Optimal Management." Cancer Treat Res 176 (2019): 127-144.
- 65. Cortés, José and Teresa Palomero. "Biology and Molecular Pathogenesis of Mature T-Cell Lymphomas." Cold Spring Harb Perspect Med 11(2021): a035402.
- 66. Karlos, Oregel, Emily Everett, Xinhai Zhang and Gayathri Nagaraj. "Complete Response in a Critically III Patient with ALK-Negative Anaplastic Large Cell Lymphoma Treated with Single Agent Brentuximab-Vedotin." Expert Rev Anticancer Ther 16(2016): 279-283.
- Kelley, Foyil and Nancy Bartlett. "Brentuximab Vedotin and Crizotinib in Anaplastic Large-Cell Lymphoma." *Cancer J* 18 (2012): 450-456.
- Antonio, Marra, Giulia Viale, Stefano A Pileri and Gabriella Pravettoni, et al. "Breast Implant-Associated Anaplastic Large Cell Lymphoma: A Comprehensive Review." *Cancer Treat Rev* 84(2020): 101963.
- Alison, Moskowitz, Matthew Lunning and Steven M Horwitz. "How I treat the peripheral T-cell lymphomas." Blood 123(2014): 2636-2644.
- 70. Francesco, Amore, Thomas Relander, Grete F Lauritzsen and Esa Jantunen, et al. "Up-Front Autologous Stem-Cell Transplantation in Peripheral T-Cell Lymphoma: NLG-T-01." J Clin Oncol 30(2012): 3093-3099.
- Gerald, Wulf, Bettina Altmann, Marita Ziepert and Francesco D'Amore et al. "Alemtuzumab Plus CHOP Versus CHOP in Elderly Patients with Peripheral T-Cell Lymphoma: The DSHNHL2006-1B/ACT-2 Trial." Leukemia 3(2021): 143-155.
- 72. Steven, Horwitz, Owen O'Connor, Barbara Pro and Tim Illidge, et al. "The Echelon-2 Trial: 5-Year Results of a Randomized, Double-Blind, Phase 3 Study of Brentuximab Vedotin and CHP (A+CHP) Versus CHOP in Frontline Treatment of Patients with CD30-Positive Peripheral T-Cell Lymphoma." Ann Oncol 33(2020): 288-298
- 73. Emmanuel, Bachy, Vincent Camus, Catherine Thieblemont and David Sibon, et al. "Final Analysis of the Ro-CHOP Phase III Study (Conducted by LYSA): Romidepsin Plus CHOP in Patients with Peripheral T-Cell Lymphoma." J Clin Oncol 40(2020): 242-251.
- Norbert, Schmitz, Lorenz Truemper, Krimo Bouabdallah and Marita Ziepert, et al. "A Randomized Phase 3 Trial of Autologous vs. Allogeneic Transplantation as Part of First-line Therapy in Poor-risk Peripheral T-NHL." *Blood* 137(2021): 2646-2656.
- Helen Ma, Owen A O'Connor and Enrica Marchi. "New Directions in Treating Peripheral T-Cell Lymphomas (PTCL): Leveraging Epigenetic Modifiers Alone and in Combination." *Expert Rev Hematol* 12 (2019):137-146.

- Owen, O'Connor, Steven Horwitz, Tamás Masszi and Achiel Van Hoof, et al. "Belinostat in Patients With Relapsed or Refractory Peripheral T-Cell Lymphoma: Results of the Pivotal Phase II BELIEF (CLN-19) Study." J Clin Oncol 23(2015): 2492-2499.
- 77. Haley, Simpson, Aki Furusawa, Kavitha Sadashivaiah and Curt I Civin et al. "STAT5 Inhibition Induces TRAIL/DR4 Dependent Apoptosis in Peripheral T-Cell Lymphoma." Oncotarget 9(2018): 16792-16806.
- Ahmed, Sawas, Helen Ma, Andrei Shustov and Pamela Hsu, et al. "Belinostat Induces High Overall Response Rate (ORR) in Patients with Relapsed or Refractory Angioimmunoblastic T-Cell Lymphoma (AITL)." Blood 134(2019):4050-4050.
- 79. Paola, Ghione, Promie Faruque, Neha Mehta-Shah and Venkatraman Seshan, et al. T follicular Helper Phenotype Predicts Response to Histone Deacetylase Inhibitors in Relapsed/Refractory Peripheral T-cell Lymphoma. *Blood Adv* 4(2020): 4640-4647.
- 80. Lorenzo, Falchi, Helen Ma, Sandra Klein and Jennifer K Lue, et al. "Combined Oral 5-Azacytidine and Romidepsin are Highly Effective in Patients with PTCL: A multicenter Phase 2 Study." *Blood* 137(2021): 2161-2170.

- Takeshi, Sugio, Kohta Miyawaki, Koji Kato and Kensuke Sasaki, et al. "Microenvironmental Immune Cell Signatures Dictate Clinical Outcomes for PTCL-NOS." *Blood Adv* 2(2018): 2242-2252.
- Youn, Kim, Martine Bagot, Lauren Pinter-Brown and Alain H Rook, et al. "Mogamulizumab Versus Vorinostat in Previously Treated Cutaneous T-cell Lymphoma (MAVORIC): An International, Open-Label, Randomised, Controlled Phase 3 Trial." Lancet Oncol 18 (2018): 1192-1204.
- Enrica, Marchi, Helen Ma, Francesca Montanari and Ahmed Sawas, et al. "The Integration of PD1 Blockade with Epigenetic Therapy is Highly Active and Safe in Heavily Treated Patients with T-Cell Lymphoma (PTCL) and Cutaneous T-Cell Lymphoma (CTCL)." *Clin Oncol* 38(2020): 8049-8049.
- Brian, Engelhardt and James E Crowe. "Homing in on Acute Graft vs. Host Disease: Tissue-Specific T Regulatory and Th17 Cells." Curr Top Microbiol Immunol 341(2010): 121-146.
- Steven, Horwitz, Paul Hamlin, Tatyana Feldman and Brian Hess, et al. "Tolerability and Response of the Novel SYK/JAK Inhibitor Cerdulatinibin in a Phase 2a Study in Relapsed/Refractory Peripheral T-Cell Lymphoma (PTCL)." Clin Oncol 36(2018): e19532-e19532.

How to cite this article: Misra, Srimanta Chandra, Gaetano Lucania, Valentina Guarino and Alberto Santagostino. " The New Era for Advancements in Peripheral T-Cell Lymphoma: A Review" *J Blood Lymph* 13(2023):303.