ISSN: 2577-0535 Open Access

Lung Cancer Symptoms, Causes and Diagnosis

Jorge P Grondona*

Hepato-Pancreato-Biliary Unit of the Oncological Surgery Centre of UNACIR HPB at the Sanatorio San Lucas of San Isidro, Provincia de Buenos Aires, Argentina

Abstract

Lung Cancer is a malignant lung tumor and a type of cancer which is characterized by uncontrolled cell growth in tissue of lung. This growth can spread beyond the lung by the process of metastasis into nearby tissue or other parts of the body. Lung cancer is also known as Lung carcinoma. The two main types are small-cell lung carcinoma and non-small-cell lung carcinoma

Keywords: Cancer • Lung Cancer • Diagnosis

Introduction

The symptoms of lung cancer are coughing including coughing up blood, weight loss, shortness of breath, chest pains and, bone pains.

The main cause of this type of cancer is mainly due to few factors such as smoking, air pollution, exposure to radon gas, exposure to asbestos.

This lung cancer is diagnosed by Imaging test, Sputum cytology, Tissue sample i.e. biopsy and then treatment is given like chemotherapy, radiation therapy, stereotactic body therapy, Immunotherapy, targeted drug therapy and, surgeries like wedge resection, segmental resection, lobectomy, pneumonectomy.

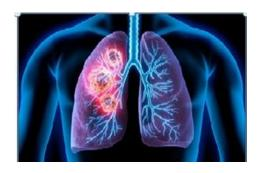

Figure 1. Patient with lung cancer.

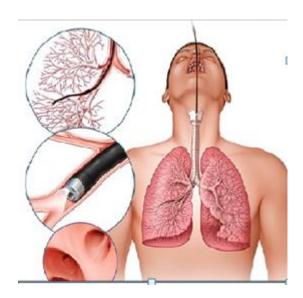

Figure 2 . Patient undergoing the treatment.

References

- Ding L, Getz G, Wheeler DA, Mardis ER, and Cibulskis K, et al. "Somatic mutations affect key pathways in lung adenocarcinoma". Nature 455 (2008):1069-1075.
- Zsuzsanna, Varga, Flammer AJ, Steiger P, and Haberecker M, et al. "Endothelial cell infection and endotheliitis in COVID-19". Lancet 395 (2020):1417-1418.

*Corresponding author: Jorge P Grondona, Hepato-Pancreato-Biliary Unit of the Oncological Surgery Centre of UNACIR HPB at the Sanatorio San Lucas of San Isidro, Provincia de Buenos Aires, Argentina; E-mail:jorgepablogrondona@gmail.com

Copyright: © 2020Grondona Jorge P. This is an open-access article distributed under the terms of the creative commons attribution license which permits unrestricted use, distribution and reproduction in any medium, provided the original author and source are credited.

Received: May 29, 2020; Accepted: June 12, 2020; Published: June 19, 2020

Grondona Jorge P J Cancer Clin Trilas, Volume 5: 2, 2020

 Yeh, C, Yeow KM, Chu SY, Pan KT, et al. Imaging findings in mandibular primitive neuroectodermal tumor: A report of a rare case and review of the literature. DentomaxillofacialRadiol (2011) 40: 451 – 456.

How to cite this article: Jorge P Grondona. "Lung Cancer Symptoms, Causes and Diagnosis". J Cancer Clin Trilas 5 (2020).48