## **Journal of Clinical Case Reports**

Case Report Open Access

# Giant Neurocysticercosis

## Hom Prasad Pant1\* and Saroj Sharma2

<sup>1</sup>Resident in Radiodiagnosis, National Academy of Medical Sciences (NAMS), BIR Hospital, Nepal <sup>2</sup>Radiodiagnosis, Consultant radiologist, National Academy of Medical Sciences, BIR Hospital, Nepal

#### **Abstract**

Neurocysticercosis is one of the common space occupying lesion of brain in Asian countries. Cysticercosis of brain can present in variable forms with or without classic scolex in cyst. As they are so common and treatable cause of new onset seizure, identification of such pathology is crucial in imaging. We are presenting a cystic lesion of brain of middle aged patient with spontaneous onset of seizure and headache. On CT scan there was large cystic lesion of white matter of right cerebral hemishere with no perilesional edema and contrast uptake. On further imaging with MRI, there were other small lesions in left cerebrum apart from large lesion detected on CT. None of the lesions showed scolex and contrast uptake. Excisional biopsy showed the lesion to be taeniasis of brain. The albendazole and steroid therapy cured the symptom of the patient. It is one of the rare pattern of common disease.

**Keywords:** Neurocysticercosis; Giant; MR imaging; Histopathology; CT scan

## **Case Report**

Male patient of age 32 years presented to OPD with history of headache for 1 year and 2 events of seizure in last 2 months. He had history of minor head injury 2 years back. Patient was walking and speaking well. On clinical evaluation, left sided limbs showed mild weakness. All other findings were within normal limit. Routine blood investigations were normal. On CT scan there was large cystic lesion in right frontal lobe measuring 5.1cm in its largest dimension (Figure 1). It was located predominantly in white matter area. Cyst had well defined margin but no definite wall could be identified separate from the brain parenchyma. There was no detectable perilesional edema. No scolex or internal dedris could be found. Provisional diagnosis of hydatid cyst of brain with differential of cystic neoplasm and porencephalic cyst was made. There was small tiny calcification noted in left cerebral hemisphere which was thought as benign calcification. MRI was done which showed large cyst as described on CT with no contrast uptake. Added to that, there were two small cysts(less than 1 cm) detected in left side of brain, none with scolex (Figure 2). Serology was done for echinococcus(hydatid) and Taenia(NCC) and it was found to be positive for tenia. So neurocysticercosis was diagnosis for for small lesion but the larger cyst was still a diagnostic dilemma and biopsy was

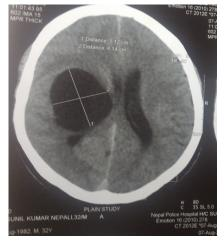

Figure 1: Plain CT scan head showing large cyst in right hemisphere with mass effect.

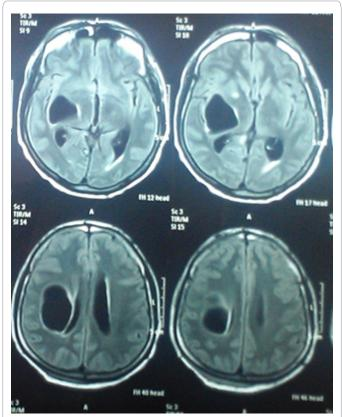

Figure 2: FLAIR image showing large cyst in right side and small hyperintense foci in basal ganglia region.

\*Corresponding author: Hom prasad pant, Resident in Radiodiagnosis, National Academy of Medical Sciences (NAMS), BIR Hospital, Nepal, Tel: 9851149035; E-mail: homprasadpant@yahoo.com

Received August 24, 2015; Accepted September 17, 2015; Published September 24, 2015

Citation: Pant HP, Sharma S (2015) Giant Neurocysticercosis. J Clin Case Rep 5: 601. doi:10.4172/2165-7920.1000601

Copyright: © 2015 Pant HP, et al. This is an open-access article distributed under the terms of the Creative Commons Attribution License, which permits unrestricted use, distribution, and reproduction in any medium, provided the original author and source are credited.

J Clin Case Rep ISSN: 2165-7920 JCCR, an open access journal

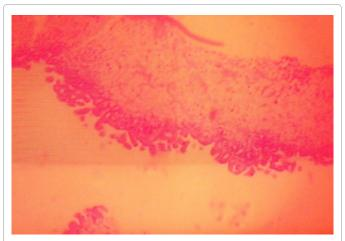

Figure 3: Microscopy of large cyst showing nondegenerated cysticercous larva.

carried out. On microscopic analysis of cyst, it was found to be active cysticercous cyst with no significant inflammation around (Figure 3). Patient was kept on albendazole and steroids and improving.

### Discussion

Neurocysticercosis(NCC) is the most common parasitic infestation of brain. It is commonly found in countries where pigs are being raised. However, because of globalisation/immigration, it is of problem to developed nations also. Humans aquire the infection by ingesting undercooked food or water and act as intermediate hosts. NCC is major public health problem which can lead to focal neurological deficit and is most common cause of aquired epilepsy [1]. On imaging, they can be detected in brain parenchyma, ventricles and cisterns. Though imaging feature of intraparenchymal disease can differ depending on stage of diasese, typically they are described as small(about 1cm size) cyst with thin wall with no or minimal edema with or without scolex [2]. Large/giant NCC is rarely diagnosed. We report a case of giant NCC [3-7].

Cysticersosis affects CNS in 50-60% cases [3]. In CNS, subaarachnoid space/cisterns are most commonly affected followed by parenchyma, ventricle and spine [4,5]. Non invasive imaging play important role in diagnosis of NCC though diagnosis is based on clinical, radiological, immunological and epidemiological parameters [6]. Serologic investigation of choice is Electro-Immuno Transfer Blot Assay (EITB) which has near 100% specificity in patients with two or more cysts [7,8]. Intraparenchymal NCC can manifest in different forms namely; vesicular, colloidal vesicular, granular nodular, nodular calcified. These morphologic appearance are best described in MRI [7]. Typical intraparenchymal cyst of taenia in brain measures 5-20 mm, and will show no or little edema and no septations [2,8]. They are usually located in gray white junction or basal ganglia and 2-4 mm scolex can be found in 50% cases [9,10].

Giant NCC is rarely described in literature as cysts measuring more than 4 or 5 cm in its largest dimension [10]. Giant NCC was not considered in our patient after CT evaluation as giant NCC are not encountered much in clinical practice. When scolex is not identified, other differential like hydatid cyst, cystic tumor and porencephalic cysts are rather thought as diagnosis. There was mass effect so porencephalic cyst was not kept in provisional diagnosis. After MRI other tiny cysts were also detected, so NCC was also kept in differential and so immunology done. Scolex may not be detected always as slice thickness, size and direction of section plane all can affect their demonstration [11]. As NCC is very common in our part, even in patient with large cyst with no scolex, NCC should be considered in differential diagnosis [11].

#### References

- (1994) Relationship between epilepsy and tropical diseases. Commission on Tropical Diseases of the International League against Epilepsy. Epilepsia 35: 80.03
- Martinez HR, Gurra RR, Elizondo G, Gonzalez J, Todd LE, et al. (1989) MR imaging in neurocysticercosis: A study of 56 cases. Am J Neuroradiol 10: 1011-1019
- Chang KH, Cho SY, Hesselink lin JR (1991) Parasitic diseases of the central nervous system. Neuroimaging Clin N America 1: 159-178.
- Palacios E, Lujambio PS, Jasso RR (1997) Computed Tomography and magnetic resonance imaging of neurocysticercosis. Semin in Roentgen 32: 325-334.
- Kimura-Hayama ET, Higuera JA, Cedillo RC (2010) Neurocysticercosis: radiology pathologic correlation radiographics. 30: 1705-1719.
- Del Brutto OH, Rajshekhar V, White AC, Tsang VC, Nash TE, et al. (2001) Proposed diagnostic criteria for neurocysticercosis. Neurology 57: 177-183.
- Garg RK (2004) Diagnostic criteria for neurocysticercosis; some modifications are needed for Indian patients. Neurol India 52: 171-177.
- Escobar A (1983) The pathology of neurocysticercosis of the central nervous system. Cysticercosis of the central nervous system. Springield, IL: Charles C Thomas, USA.
- Teitelbaum GP, Otto RJ, Lin M (1989) MR imaging of neurocysticercosis. AJR Am J Roentgenol 153: 857-866.
- Colli BO, Martelli N, Assirati JA (1995) Surgical treatment of cysticercosis of the central nervous system. Neurosurgery Quarterly 5: 34-35.
- Suh DC, Chang KH, Han MH, Lee SR, Han MC, et al. (1989) Unusual MR manifestations of neurocysticercosis. Neuroradiology 31: 396-402.