

**Research Article** 

**Open Access** 

# A Novel Non-Sense Mutation in a Senegalese Patient with Hermansky-Pudlak Type 1 Syndrome

#### Ndiaye R<sup>1\*</sup>, Dia Y<sup>1</sup>, Lasseaux E<sup>2</sup>, Mbaye S<sup>1</sup>, Plaisant C<sup>2</sup>, Diop JPD<sup>1</sup>, Ba SA<sup>1</sup>, Mbengue B<sup>3</sup>, Ly F<sup>4</sup>, Arveiler B<sup>2</sup> and Dieye A<sup>3</sup>

<sup>1</sup>Laboratory of Human Genetics, Faculty of Medicine, Pharmacy and Odontology, University Cheikh Anta Diop, Dakar, Senegal <sup>2</sup>CHU de Bordeaux, Laboratoire de Génétique Moléculaire, Service de Génétique Médicale, F-33000, Bordeaux, France <sup>3</sup>Department of Immunology, Faculty of Medicine, Pharmacy and Odontology, University Cheikh Anta Diop, Dakar, Senegal <sup>4</sup>Dermatology Unit, Institute of Social Hygiène, Dakar, Senegal

#### Abstract

Hermansky-Pudlak syndrome (HPS) is a rare inherited multisystem disorder characterized by oculocutaneous albinism and diathesis, and in some patients with pulmonary fibrosis. It is caused by defective biogenesis and trafficking of lysosome-related organelles. Genetically HPS is heterogeneous, and ten loci have been identified as causative genes. The majority of these genes encode subunits of multi-protein complexes named biogenesis of lysosomes-related organelles complex. Mutations within HPS1 and HPS4 genes lead to pulmonary fibrosis in HPS type1 and type 4 patients respectively and are the leading cause of mortality. A 14 years Senegalese boy who was initially diagnosed with oculocutaneous albinism was recruited with his father after informed consent for genetic analysis. In his clinical history, there was no bleeding tendency or clinical episodes of hemorrhagic diathesis. One of his sisters had albinism and died from lung complications at the age of 15 years. The patient was referred to the pneumology department of Fann Hospital in Dakar for further explorations. The high-resolution computed tomography (HRCT) scans of the lungs revealed no evidence of diffuse interstitial lung disease, pleuropericardial effusion, bronchiectasis, pulmonary hypertension, intra pulmonary/mediastinal mass or lymphadenopathy. Mutation screening by Albinism NGS panel identified a homozygous mutation located in exon 6 of the HPS1 gene, c.421C>T (p.Gln141\*), in the Proband while his father showed heterozygosity for this mutation. The parents of the proband are not consanguineous and this may suggest a common allele of HPS1 among Senegalese people. Patients with oculocutaneous albinism should therefore be evaluated for Hermansky-Pudlak syndrome by mutational screening within the ten HPS genes.

Keywords: Hermanski-Pudlak; HPS1 gene; Mutation; Senegal

# Introduction

Hermansky-Pudlak syndrome (HPS) is an autosomal recessive disorder characterized by oculocutaneous albinism and diathesis [1]. Some HPS patients present additional symptoms, including granulomatous colitis, immunodeficiency, cardiomyopathy, renal failure and pulmonary fibrosis [2-5]. HPS is a multisystem disorder due to disruption of the biogenesis of the lysosomes and related organelles such as melanosomes in melanocytes, dense bodies in platelets, lamellar bodies in type-2 pneumocytes (2PC) and lytic granules in cytotoxic T lymphocytes.

Genetically, HPS is a heterogeneous disorder. Almost ten loci have been linked to this mendelian trait [6]. Among these genes, *HPS1* and *HPS4* encode subunits of a multi-protein complex named biogenesis of lysosome-related organelles complex 3 (BLOC-3) [7]. The localization and functions of this multi-protein complex have not yet been well defined. It has been shown that BLOC-3 plays a role in the movement of late endocytic organelles by time-lapse fluorescence microscopy [8].

Patients with HPS type 1 or HPS type 4 have an increased risk of developing lung fibrosis [9,10]. This particular clinical feature seems to be the result of the disruption in the biogenesis organelles of the lysosomal system, particularly in lamellar bodies in 2PCs, involved in the storage and the secretion of pulmonary surfactant [11]. The deleterious lesion of 2PCs, could lead to the activation of fibroblasts that produce and secrete excess extracellular matrix leading to lung fibrosis [12]. The average age of the occurrence of pulmonary symptoms was estimated at 35 years [9]. Molecular characterization and different HPS1 phenotypes suggested that differentially truncated HPS1 polypeptides may have different effects on the cellular function [13].

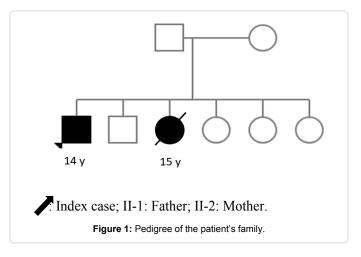

\*Corresponding author: Dr. Rokhaya Ndiaye, Diallo Laboratory of Cytology, Cytogenetics and Reproductive Biology, Le Dantec Hospital, Dakar, Senegal, Tel: +221 33 823 58 96; E-mail: rokhaya9.ndiaye@ucad.edu.sn

Received March 10, 2019; Accepted March 19, 2019; Published March 22, 2019

Citation: Ndiaye R, Dia Y, Lasseaux E, Mbaye S, Plaisant C, et al. (2019) A Novel Non-Sense Mutation in a Senegalese Patient with Hermansky-Pudlak Type 1 Syndrome. J Mol Genet Med 13: 415 doi:10.4172/1747-0862.1000415

**Copyright:** ©2019 Ndiaye R, et al. This is an open-access article distributed under the terms of the Creative Commons Attribution License, which permits unrestricted use, distribution, and reproduction in any medium, provided the original author and source are credited

Here we report a novel non-sense mutation of *HPS1* gene in a Senegalese patient with Hermansky-Pudlak type 1 syndrome.

Citation: Ndiaye R, Dia Y, Lasseaux E, Mbaye S, Plaisant C, et al. (2019) A Novel Non-Sense Mutation in a Senegalese Patient with Hermansky-Pudlak Type 1 Syndrome. J Mol Genet Med 13: 415 doi:10.4172/1747-0862.1000415

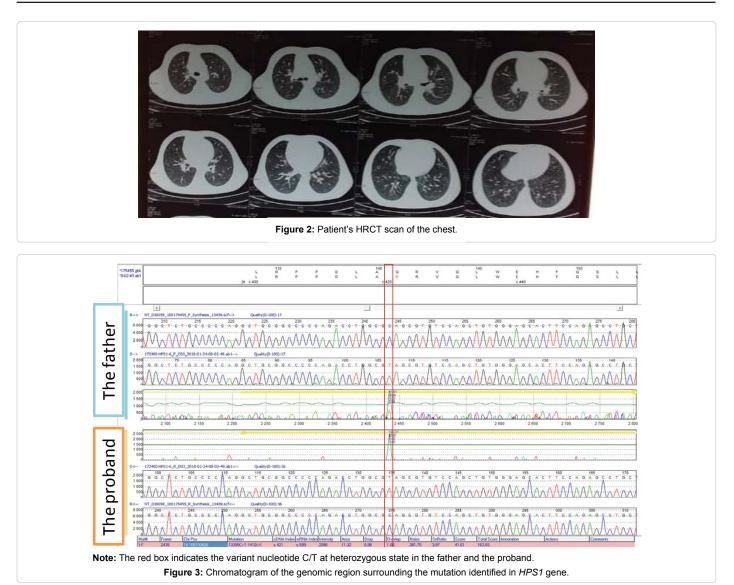

# **Population and Methods**

## **Patient information**

After informed consent from his father, a 14 years old boy clinically diagnosed with oculocutaneous albinism was recruited for molecular characterization. In his clinical history, there was no bleeding tendency or clinical episodes of hemorrhagic diathesis. He presented additional symptoms including cough and dyspnea. One of his sisters had albinism and died from lung complications at the age of 15 years. Three sisters and one brother showed no symptoms. His parents were not consanguineous (Figure 1).

The patient was referred to the pneumology department of Fann Hospital in Dakar for further explorations. The high-resolution computed tomography (HRCT) scans of the lungs showed no evidence of diffuse interstitial lung disease, pleuropericardial effusion, bronchiectasis, pulmonary hypertension, intra pulmonary/mediastinal mass or lymphadenopathy (Figure 2).

# Methods

Blood samples were collected from the patient and his father for

genetic analyses. Informed consent was obtained from the patient and his father. Genomic DNA was extracted using Qiagen Kit (Qiagen, Hildel, Germany).

DNA were analyzed by Next Generation Sequencing (NGS) of a multigene panel that includes *TYR*, *OCA2*, *TYRP1*, *SLC45A2*, *SLC24A5*, *C10orf11/LRMDA*, *GPR143*, *SLC38A8*, *HPS1*, *AP3B1*, *HPS3*, *HPS4*, *HPS5*, *HPS6*, *DTNBP1*, *BLOC1S3*, *BLOC1S6*, *AP3D1*, and *LYST*. The mutations identified by NGS, were confirmed by Sanger sequencing method.

## Results

Screening of the 19 known albinism-related genes identified a homozygous mutation located in exon 6 in the *HPS1* gene, c.421C>T (p.Gln141\*) in the proband, while his father showed heterozygosity for this mutation (Figure 3). This mutation is neither present in the ClinVar database (http://www.ncbi.nlm.nih.gov/clinvar/) nor in a large series of 990 patients with albinism [14,15]. It therefore constitutes a novel nonsense mutation in the *HPS1* gene.

## Discussion

The clinical features of HPS result from defects in proteins

required for the normal assembly, maturation, or structure of different organelles. Until now, ten loci have been identified and each lead to an HPS subtype. HPS1 is the most common subtype of Hermansky–Pudlak syndrome [16-18]. The present study reports a nonsense mutation, c.421C >T (p.Gln141\*) of *HPS1* gene in a 14 years old Senegalese boy. This mutation introduces a premature stop codon in the *HPS1* transcript and predictably leads to the synthesis of a truncated protein of 141 residues or a nonsense-mediated mRNA decay (NMD) which results in degradation of a gene at RNA level without producing protein.

This mutation is neither present in the ClinVar database, nor in a large series of 990 patients with albinism [14,15]. It therefore constitutes a novel nonsense mutation of the *HPS1* gene. The parents of the proband are not consanguineous. While the mother wasn't available for testing, the heterozygosity of the father suggests this may represent a common allele of *HPS1* among Senegalese people.

*HPS1* is common in many populations worldwide. In fact, 55 *HPS1* mutations have been described. In Africa, HPS patients have not been reported so far, to the best of our knowledge [19]. However, in northwest of Puerto Rico, a 16-pb duplication in exon 15 of *HPS1* with a founder effect is the most common pathogenic variant [16,19]. This variant is not prevalent in other countries. Other HPS1 frameshift mutations, missense mutations and splice site mutations have been reported worldwide [13,16,20]. These mutations may generate a protein with predictably compromised function. Non-sense mutation does not always produce truncated protein, it could also induce nonsense-mediated mRNA decay (NMD), which results in degradation at RNA level without producing protein. NMD is a translation-coupled mechanism that eliminates mRNAs containing premature translation-termination codons [21].

*HPS1* and *HPS4* are components of a heterodimer named BLOC-3 complex, which shares no homology with other known proteins [7]. The N and C-terminal domains of *HPS1* interact with the N-terminal and middle region of *HPS4* to form the complex [22]. The precise function of BLOC-3 is not well known, but it is believed to be involved in lysosome and late endosome biogenesis and transport [11].

Besides oculocutaneous albinism, HPS1 and HPS4 patients have an increased risk of developing lung fibrosis [9]. HPS1 patients generally manifest symptoms of pulmonary fibrosis in middle age [9]. The HRCT of the studied proband revealed no evidence of diffuse interstitial lung disease, bronchiectasis, pulmonary hypertension, intra pulmonary/mediastinal mass or lymphadenopathy. The absence of pulmonary fibrosis in the proband might be due to his relatively young age. Carmona-Rivera described a 16-year-old boy with no pulmonary symptoms in HPS-1 [16]. The reason for lung fibrosis is unclear, but it probably reflects the relevant role of BLOC-3 in the biogenesis and function of lamellar bodies of 2PC [11]. The clinical phenotypes associated with differentially truncated HPS polypeptides may suggest different functional consequences at the subcellular level [13]. The truncated HPS1 polypeptide might be less likely to interact with HPS 4 polypeptide in BLOC-3. Another mechanism that might explain the onset of lung fibrosis in HPS1 and HPS4 patients is the interaction between Galectin-3 and chitinase-like protein chitinase 3-like-1(CHI3L1). The prototypic CHI3L1 plays a protective role in the lung by ameliorating cell death and stimulating fibroproliferative repair [23]. Galectin-3 contributes to the exaggerated injury and fibroproliferative repair responses in HPS 1 patients by altering the antiapoptotic and fibroproliferative effects of CHI3L1 and its receptor complex in a tissue compartment-specific manner [24]. It is therefore relevant to do regular clinical monitoring in HPS1 patients, starting in early adulthood.

# Conclusion

The prevalence of HPS is unknown in the Senegalese population. Senegalese patients with oculocutaneous albinism should therefore be evaluated for Hermansky-Pudlak syndrome by mutational screening of the ten *HPS* genes (AP3B1, *AP3D1* BLOC1S3, BLOC1S6, DTNBP1, HPS1, HPS3, HPS4, HPS5, HPS6). The identification of a recessive mutation in a non-consanguineous family may suggest a common allele of *HPS1* among Senegalese people. Meanwhile, this need to be confirmed in a large cohort of health controls from Senegalese population.

#### Acknowledgements

We thank the participants for their cooperation and the Senegalese association of Albinos. The authors acknowledge support from the Laboratory of Molecular Genetics of Pellegrin Hospital, Bordeaux, France.

#### Competing Interests

The authors declare that they do not have any competing interests.

#### References

- Hermansky F, Pudlak P (1959) Albinism associated with hemorrhagic diathesis and unusual pigmented reticular cells in the bone marrow: Report of two cases with histochemical studies. Blood 14: 162-169.
- Lozynska LY, Plawski A, Lozynska MR (2018) Variant of rare Hermansky -Pudlak syndrome associated with granulomatous colitis: Diagnostics, clinical course and treatment. Exp Oncol 40: 73-78.
- Ammann S, Schulz A, Krageloh-Mann I (2016) Mutations in AP3D1 associated with immunodeficiency and seizures define a new type of Hermansky-Pudlak syndrome. Blood 127: 997-1006.
- Abdullah N, Davis NF, Quinn J (2018) Living donor renal transplant in a patient with end-stage renal disease due to Hermansky-Pudlak syndrome. BMJ Case Rep 1: 1-2.
- El-Chemaly S, O'Brien KJ, Nathan SD (2018) Clinical management and outcomes of patients with Hermansky-Pudlak syndrome pulmonary fibrosis evaluated for lung transplantation. PLoS One 13: e0194193.
- Huizing M, Malicdan MCV, Gochuico BR (1993) Hermansky-Pudlak syndrome. In: Gene Reviews Seattle, Washington, USA.
- Martina JA, Moriyama K, Bonifacino JS (2003) BLOC-3, a protein complex containing the Hermansky-Pudlak syndrome gene products HPS1 and HPS4. J Biol Chem 278: 29376-29384.
- Falcon-Perez JM, Nazarian R, Sabatti C (2005) Distribution and dynamics of Lamp1-containing endocytic organelles in fibroblasts deficient in BLOC-3. J Cell Sci 118: 5243-5255.
- Brantly M, Avila NA, Shotelersuk V (2000) Pulmonary function and highresolution CT findings in patients with an inherited form of pulmonary fibrosis, Hermansky-Pudlak syndrome, due to mutations in HPS-1. Chest 117: 129-136.
- Anderson PD, Huizing M, Claassen DA (2003) Hermansky-Pudlak syndrome type 4 (HPS-4): Clinical and molecular characteristics. Hum Genet 113: 10-17.
- Huizing M, Helip-Wooley A, Westbroek W (2008) Disorders of lysosomerelated organelle biogenesis: Clinical and molecular genetics. Ann Rev Genom Hum Genet 9: 359-386.
- Yang J, Wheeler SE, Velikoff M (2013) Activated alveolar epithelial cells initiate fibrosis through secretion of mesenchymal proteins. Am J Pathol 183: 1559-1570.
- Oh J, Bailin T, Fukai K (1996) Positional cloning of a gene for Hermansky-Pudlak syndrome, a disorder of cytoplasmic organelles. Nat Genet 14: 300-306.
- 14. http://www.ncbi.nlm.nih.gov/clinvar/.
- Lasseaux E, Plaisant C, Michaud V (2018) Molecular characterization of a series of 990 index patients with albinism. Pigment Cell Melanoma Res 31: 466-474.
- Carmona-Rivera C, Golas G, Hess R (2011) Clinical, molecular and cellular features of non-Puerto Rican Hermansky-Pudlak syndrome patients of Hispanic descent. J Investigative dermatology 131: 2394-2400.
- 17. Gonzalez-Conejero R, Rivera J, Escolar G (2003) Molecular, ultrastructural

Page 4 of 4

and functional characterization of a Spanish family with Hermansky-Pudlak syndrome: Role of insC974 in platelet function and clinical relevance. Br J Haematol 123: 132-138.

- Wei A, Lian S, Wang L (2009) The first case report of a Chinese Hermansky-Pudlak syndrome patient with a novel mutation on HPS1 gene. J Dermatol Sci 56: 130-132.
- Cooper EVB, Stenson PD, Phillips AD, Evans K, Heywood S, et al. (2017) The human gene mutation database at the Institute of Medical Genetics in Cardiff. Br J Haematol 1: 5-11.
- Ito S, Suzuki T, Inagaki K (2005) High frequency of Hermansky-Pudlak syndrome type 1 (HPS1) among Japanese albinism patients and functional analysis of *HPS1* mutant protein. J Invest Dermatol 125: 715-720.
- 21. Brogna S, Wen J (2009) Nonsense-mediated mRNA decay (NMD) mechanisms. Nat Struct Mol Biol 16: 107-113.
- 22. Carmona-Rivera C, Simeonov DR, Cardillo ND (2013) A divalent interaction between HPS1 and HPS4 is required for the formation of the biogenesis of lysosome-related organelle complex -3 (BLOC-3). Biochimica et Biophysica Acta 1833: 468-478.
- Zhou Y, He CH, Herzog EL (2015) Chitinase 3-like-1 and its receptors in Hermansky-Pudlak syndrome-associated lung disease. J Clin Invest 125: 3178-3192.
- 24. Zhou Y, He CH, Yang DS (2018) Galectin-3 interacts with the CHI3L1 axis and contributes to Hermansky-Pudlak syndrome lung disease. J Immunol 200: 2140-2153.